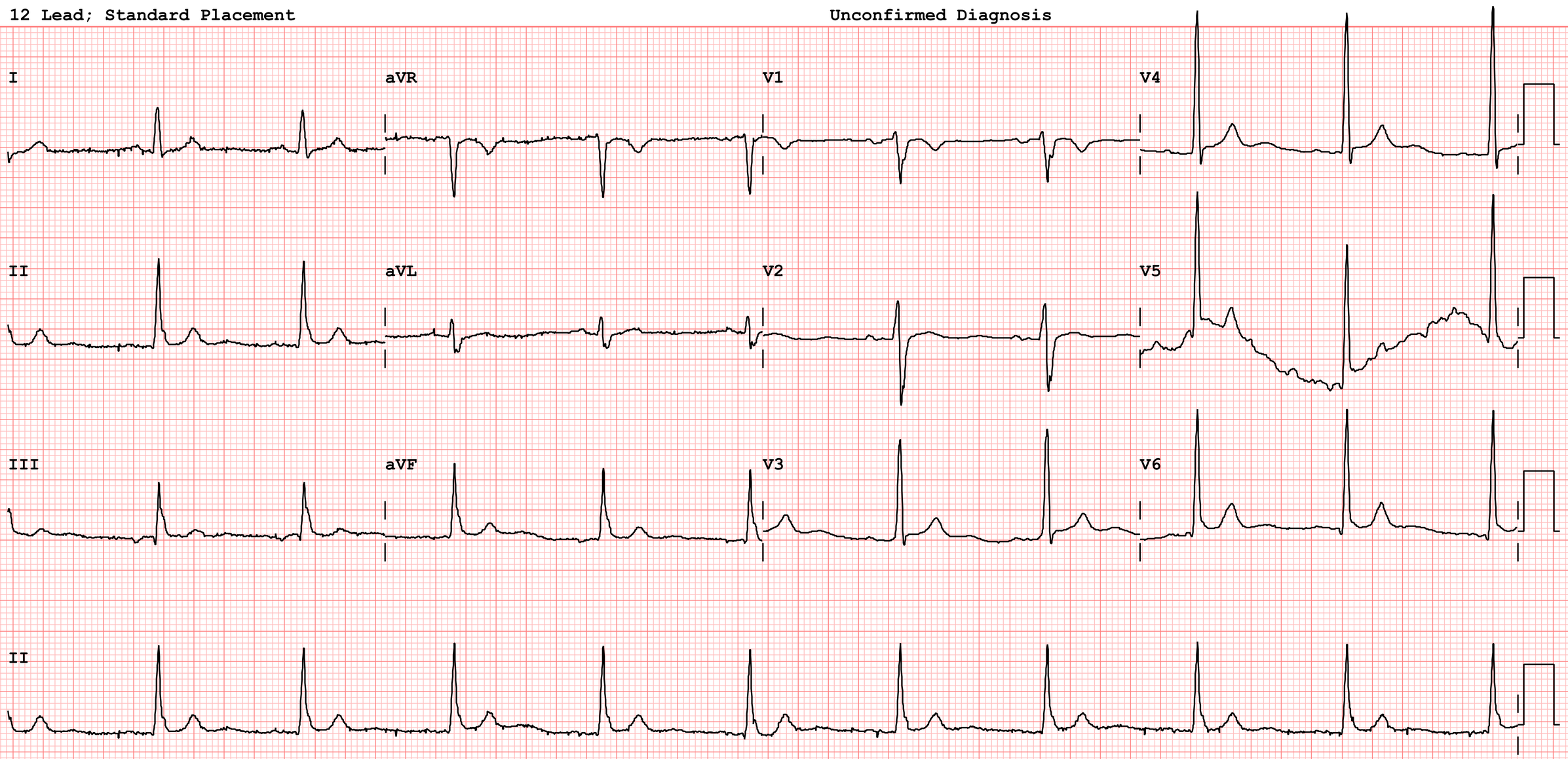
MUDDAMALLA RAMESH 28/09/2022 11:32:34

48 Years Male SRINIVASA HEART CENTRE,HNK,WGL.

Rate	61	. SINUS RHYTHM.....normal P axis, V-rate 50- 99
RR	984	. NONSPECIFIC INTRAVENTRICULAR CONDUCTION DELAY.....QRSd >115mS, not LBBB/RBBB
PR	183	. ST ELEV, PROBABLE NORMAL EARLY REPOL PATTERN.....ST elevation, age<55
QRSD	115	. BASELINE WANDER IN LEAD(S) V5,V6
QT	370	
QTcB	373	
QTcF	372	
--AXIS--		
P	-20	
QRS	62	
T	44	

- ABNORMAL ECG -

12 Lead; Standard Placement Unconfirmed Diagnosis



Device: Speed: 25 mm/sec Limb: 10 mm/mV Chest: 10.0 mm/mV F 60~ 0.15-150 Hz 100B CL P?